

CYTOGENETIC ANALYSIS REPORT

Patient Name:	SAMPLE, JOHN	Cytogenetics Number:	NXX-XXXX
Date of Birth:	01/01/1981	Cust. Specimen ID:	XX-XXXX
Sex:	Male	Collection Date:	11/08/2016
Sample Type:	BONE MARROW	Received Date:	11/09/2016
Physician:	JANE DOCTOR, M.D.	Reported Date:	11/10/2016
Clinical Data:	ANEMIA, RULE OUT MDS		

ABNORMAL RESULTS: 47,XY,+8[10]/46,XY[10]

INTERPRETATION: G-banded chromosome analysis shows an abnormal male karyotype with gain (trisomy) of chromosome 8 in ten of twenty metaphase cells examined. Ten metaphase cells show an apparently normal male karyotype. Trisomy 8 is a recurrent abnormality seen primarily in myeloid neoplasms including MDS, MPNs and AML. When seen as a sole anomaly, it is not considered definitive evidence for MDS in the absence of morphological criteria, based on WHO classification. Trisomy 8 has been reported to generally be associated with an intermediate prognosis in MDS according to the IPSS-R.

Garcia-Manero, G. Myelodysplastic syndromes: 2015 Update on diagnosis, risk-stratification and management. American Journal of Hematology, Vol. 90, No. 9, September 2015

Schanz, J, et al., New comprehensive cytogenetic scoring system for primary myelodysplastic syndromes (MDS) and oligoblastic acute myeloid leukemia after MDS derived from an international database merge. J Clin Oncol. 2012 Mar 10;30(8):820-9

Greenberg, Tuechler, Schanz et al, Revised International Prognostic Scoring System (IPSS-R) for Myelodysplastic Syndrome, Blood 120: 2454, 2012.

CPT codes: 88237x2, 88264, 88280x4, 88291

Metaphases Counted:	20	Banding Technique:	G-BANDS
Metaphases Analyzed:	16	Banding Level:	350-400
Metaphases Karyotyped:	4	Cultures Established:	2

JANE DOCTOR, M.D.
SAMPLE HOSPITAL
1234 MEDICAL CENTER DRIVE
CITY, ST 00000



CYTOGENETIC ANALYSIS REPORT

Patient Name: SAMPLE, JOHN
Date of Birth: 01/01/1981

Cytogenetics Number: NXX-XXXX
Cust. Specimen ID: XX-XXXX



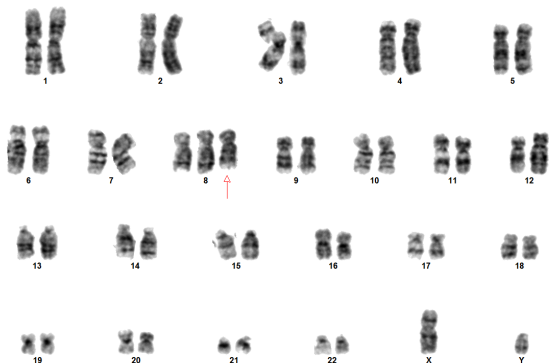

47,XY,+8

We will exercise our best efforts to accurately analyze the chromosome karyotypes of this specimen. However, the level of resolution in this G-banded analysis does not exclude the presence of small structural abnormalities.

Reviewed By:

INDIRA MEHTA, PH.D.

JANE DOCTOR, M.D.
SAMPLE HOSPITAL
1234 MEDICAL CENTER DRIVE
CITY, ST 00000

